

AUTHOR CORRECTION

OPEN



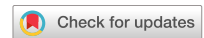

Author Correction: Defining features of hereditary lobular breast cancer due to *CDH1* with magnetic resonance imaging and tumor characteristics

Lauren A. Gamble, Paul H. McClelland , Martha E. Teke, Sarah G. Samaranayake , Paul Juneau , Amber L. Famiglietti , Andrew M. Blakely , Bernadette Redd and Jeremy L. Davis

npj Breast Cancer (2023)9:87; <https://doi.org/10.1038/s41523-023-00593-4>

Correction to: *npj Breast Cancer* <https://doi.org/10.1038/s41523-023-00585-4>, published online 27 September 2023

In this article, the labels on the left-hand side of Figure 1 did not display properly. The original article has been corrected.



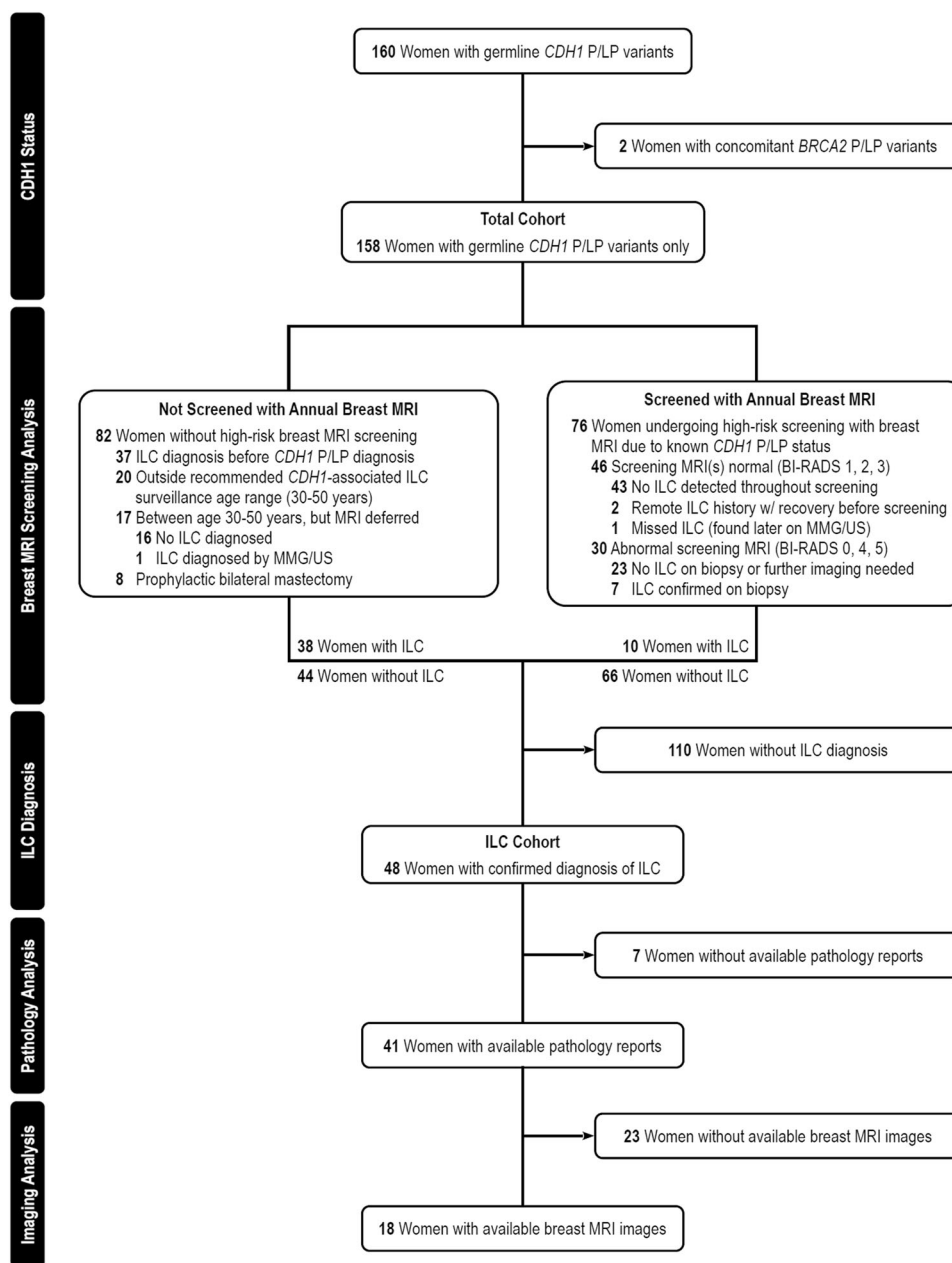

Open Access This article is licensed under a Creative Commons Attribution 4.0 International License, which permits use, sharing, adaptation, distribution and reproduction in any medium or format, as long as you give appropriate credit to the original author(s) and the source, provide a link to the Creative Commons license, and indicate if changes were made. The images or other third party material in this article are included in the article's Creative Commons license, unless indicated otherwise in a credit line to the material. If material is not included in the article's Creative Commons license and your intended use is not permitted by statutory regulation or exceeds the permitted use, you will need to obtain permission directly from the copyright holder. To view a copy of this license, visit <http://creativecommons.org/licenses/by/4.0/>.

This is a U.S. Government work and not under copyright protection in the US; foreign copyright protection may apply 2023